# First in human imaging of <sup>68</sup>Ga-EphA2 BRC® in a pancreatic cancer patient

<sup>68</sup>Ga-EphA2 BRC®-PET/CT



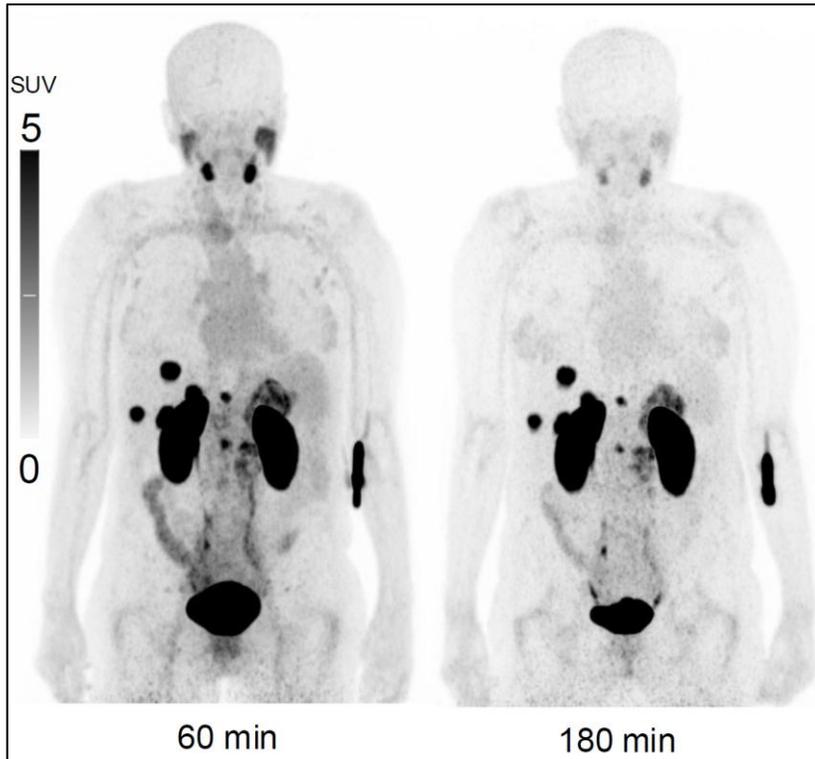

- ▶ Low background, clear visualization of tumors at early timepoints
- ▶ Salivary gland uptake - washout observed over 180 min



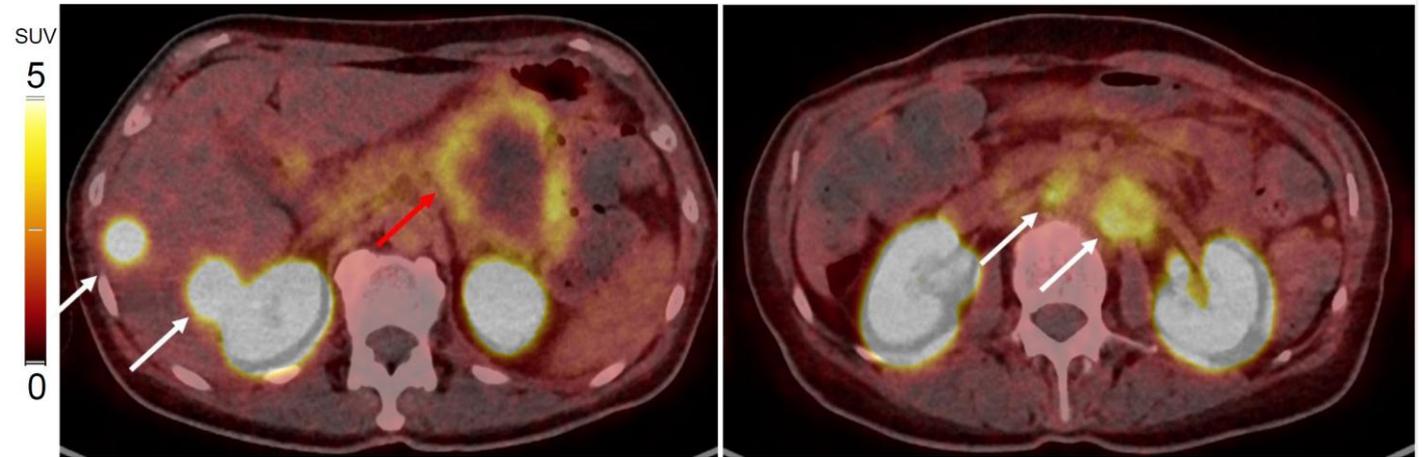

- ▶ White arrows: liver metastases
- ▶ Red arrow: primary tumor with central necrosis
- ▶ White arrows: lymph node metastases

Lesion	SUVmax (g/mL)	
	60 min	180 min
<b>Primary</b>		
Pancreatic mass	5.20	5.08
<b>Metastases</b>		
Liver (various)	10.67 – 14.43	9.59 – 11.89
Lymph node (various)	4.49 – 6.40	3.61 – 5.93